





National Cancer Institute, Jhajjar, Haryana
 NCI No. 256705 Re Visit Date: 01/04/2023
 Clinic: Medical Oncology NCI Clinic No.
 Dept. MEDICAL ONCOLOGY NCI
 General Staff UHID-105385182
 Name ANSHUVI Sex: Age: 9 Yrs
 D.D. MANSI Room 3 (SKH) Mansi
 Phone No. 836918369
 Address: OPFAZABAD, UTTAR PRADESH, INDIA
 9005254382



OF MEDICAL SCIENCES
 INSTITUTE, JHAJJAR
 CLEAR MEDICINE

National Cancer Institute, Jhajjar, Haryana
 NCI No. 256705 Re Visit Date: 01/04/2023
 Request form for Positron Emission Tomography (PET) Scan
 (Please Note: Scan will not be done if form is not properly filled)

Name: Anshuvi Age: 9 Yrs. Sex: M F

Referred by: Dr. Aparna / Dr. Babita / Dr. Akhila Requisition Date: 27/11/2023

UHID No./ Clinic / Dept.:

Brief Clinical History:

Maxillary PNET
 TPI - 2 months
 - soft tissue mass in right
 stable size of mass elbow
 Jan -> October ~ 13 x 2.7 cm

Treatment History:

Plan: PET/CT to look for recurrence

Past History DM HT TB Renal failure Previous Malignancies

Investigations:

Blood Sugar KFT Fasting 23/11/23 PP 8:00 AM Random 157500 Date: 23/11/23
 Urea _____ Creatinine _____ BP _____ PR _____ Height _____ Weight _____

Ultrasound / ECHO / CT / MRI / Plain / Contrast:

Previous Nuclear Medicine / PET: No. & Date

Indication of PET / CT: Initial Dx / Staging / Treatment Resp. Monitoring / Restaging / Prognostication

Desired Study: Whole Body PET (Eyes to thighs) Brain only Cardiac only

Deepak
SR MD
[Signature]

12/10/23

= Ewing's sarcoma
? recurrence

~~Parent~~

wants to cure after 27/10/2023

(133) 12pm

7 OCT 2023
Mo

ENT review for Biopsy

DETECT WB

F/U-29/11/23

Deep
Sharma

(79) 10:00 AM

TO CANKIDS

Kindly help pt

in investigations & treatment
if possible

डॉ. आनम शर्मा / Dr. Anam Sharma, MD, DM
सहायक आचार्य / Assistant Professor
सिखा संत निवा / Dept. of Medical Oncology
टी. ३० सभाग, एन. सी. ई. अहाड़ा
आर. बी. एस. सं. निवा / AIMS, New Delhi

दिनांक - Date

उपचार - Treatment

18 DEC 2023

PRC-15 dilate.
(B) c/tropac

Do A - 26/12/23

Wd 3B

7:30 AM

Referral

to

22/12/23

Wd 3B

7:30 am

(22) Dr. Diksha

Kindly examine (L) Cal Lt

[Signature]

B/K. IAC

(*) ~~7AC~~ 7AC

(R) PSC

2AC (eye JUST TEARS) 0000

(L) Intense redness
Lalacac

(29)

USG R/E T/P/B/T

(R) Mucopurulent

(R) Minimal conjunctival redness
attached.
Choroidal
Lobulated

(L) Dr. Diksha
PSC

(L) Mucopurulent + 10L

नेत्र इंद्रिय सर्वश्रेष्ठ उपहार है जिनका मनुष्य जीवन में दान करना परमश्रेष्ठ है। EUP
आँखों की पूर्ण रक्षा कीजिए ताकि ये आपकी रक्षा कर सकें।
Eyes are God's most precious gift to man kind and eye donation is the most noble deed.
Please take full care of them so that they can take care of you.

(L) Anecdotal
Reli...
[Signature]



All India



Delhi



NCT No. 256795
 Centre: National Cancer Institute, Delhi, India
 Dept: MEDICAL ONCOLOGY NCI
 Name: ANSHUVI
 Date: 27/12/23
 Phone No. 44000000
 Address: 77 SARADWATI ENCLAVE, DELHI, INDIA



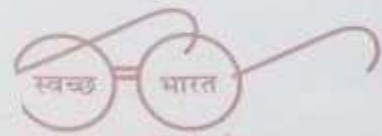

एक कदम स्वच्छता की ओर

DEC 2023

PNET - Palanayaal Smi

Recurrence
27/12/23

DMH Dissection

cd/w by - Akash rha

(ITRT plan)

20 DECHO (outside)